



SIB

Società Italiana del Basicranio

Neurinoma Gigante Vestibolare

Dr.G.Grimod

Dr.ssa M.Verlotta

Dr.F.Guerrini

Neurochirurgia Lecco

g.grimod@gmail.com

Paziente di 50 anni. Libero professionista . Da tempo acufeni e successiva ipo-
anacusia sinistra

Audiometria: anacusia sinistra.

Esegue RMN encefalo

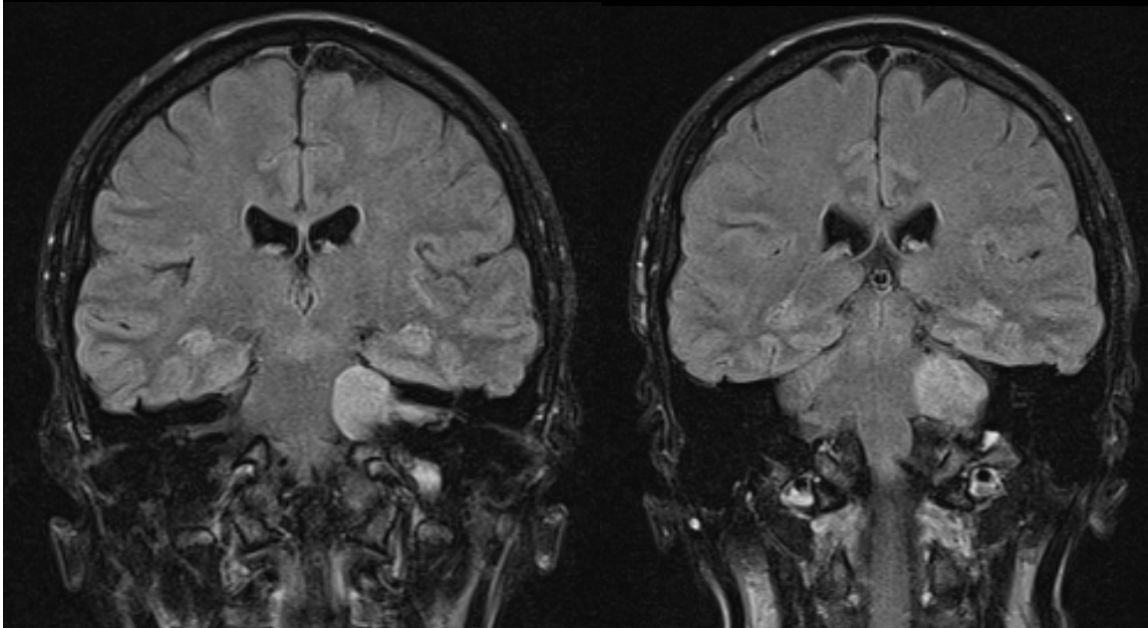

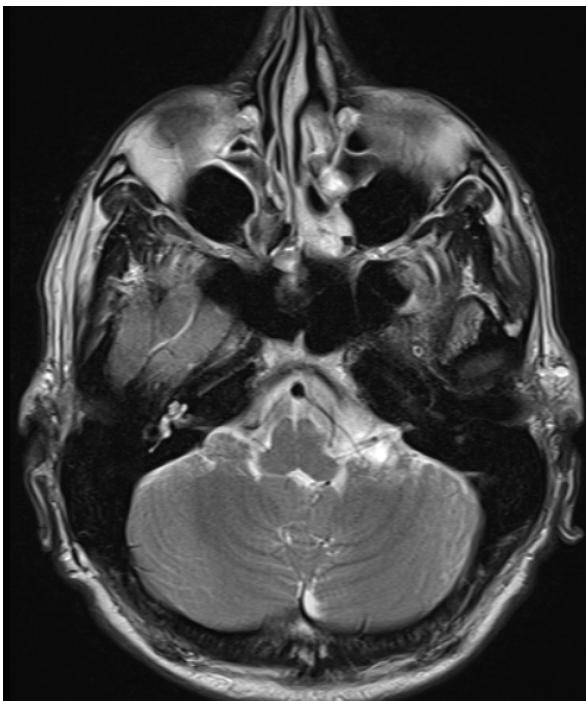

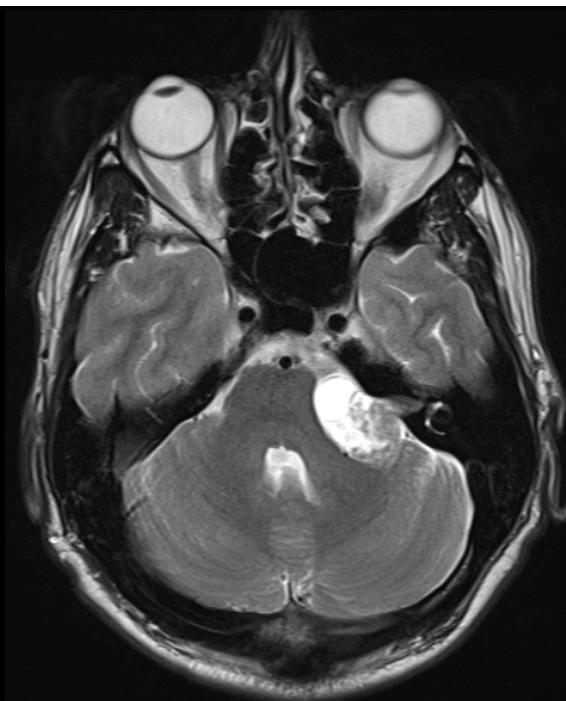

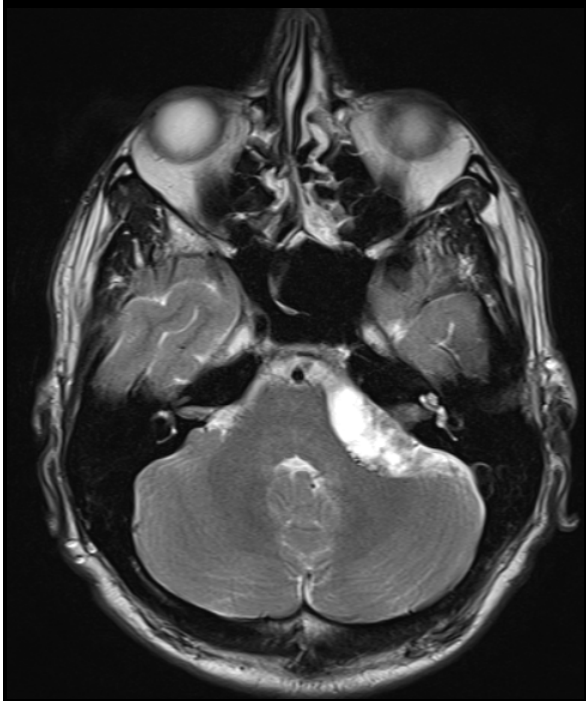

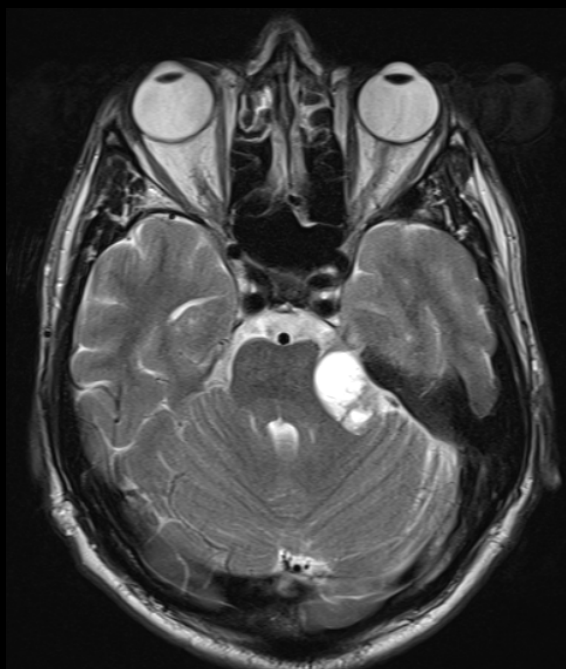

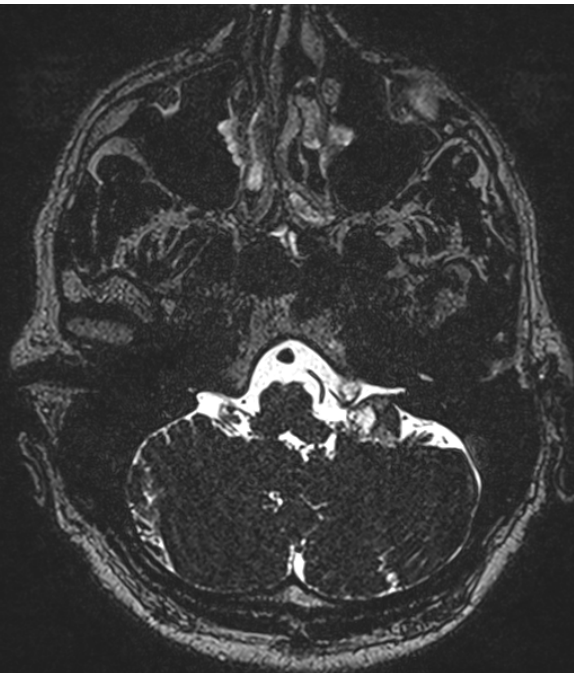

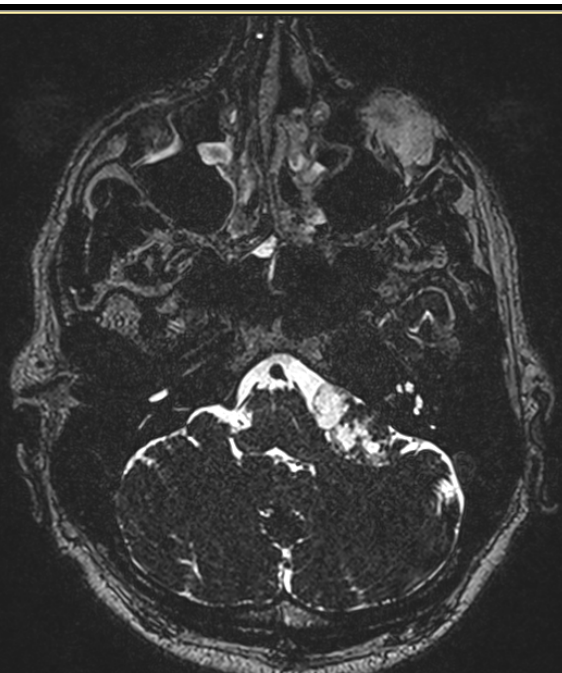

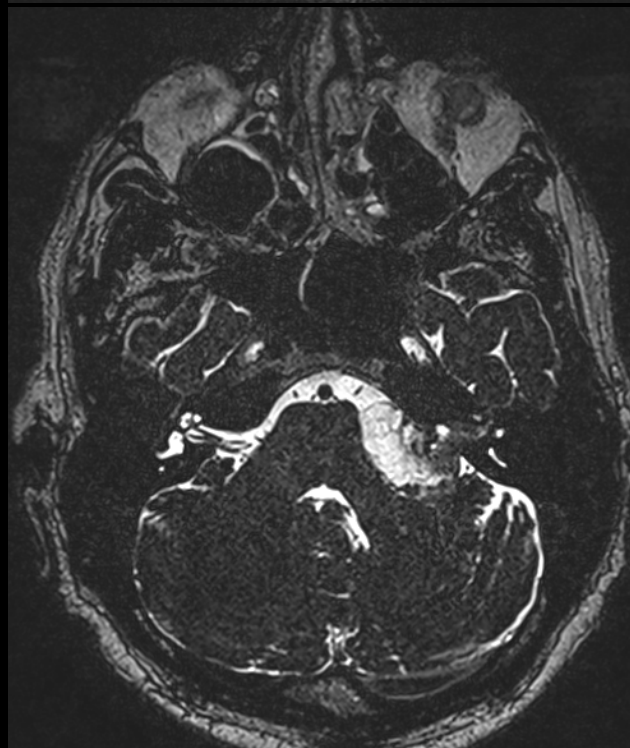

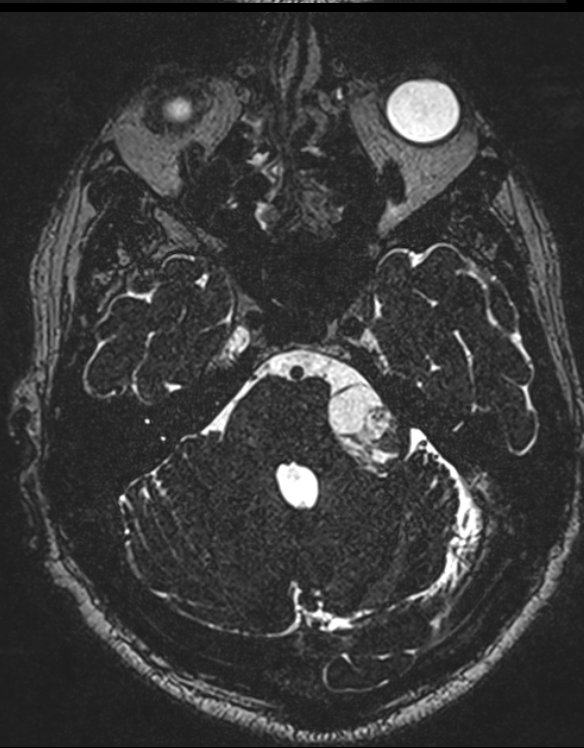

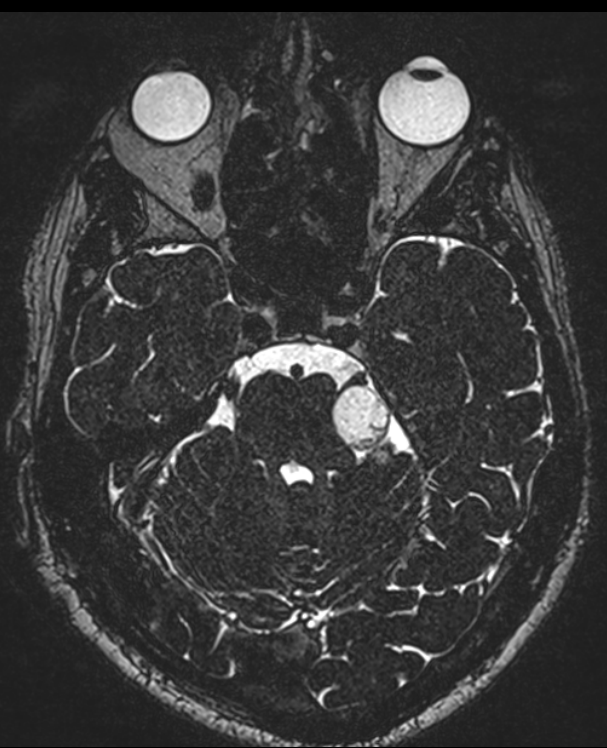

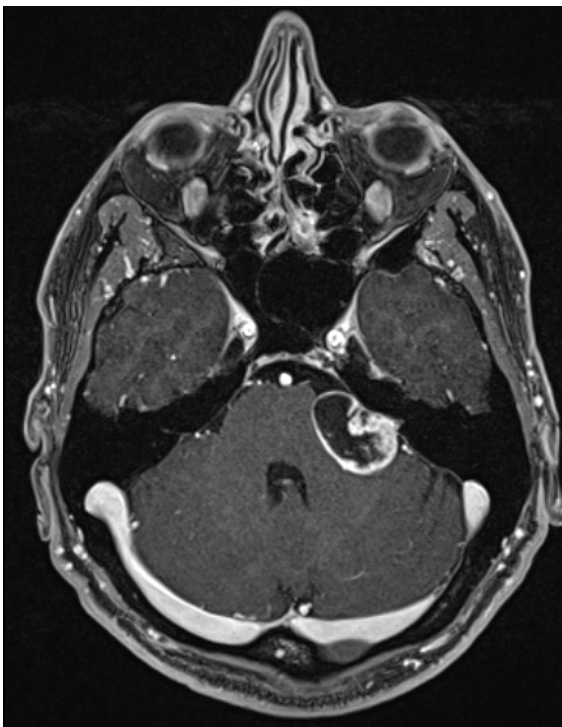

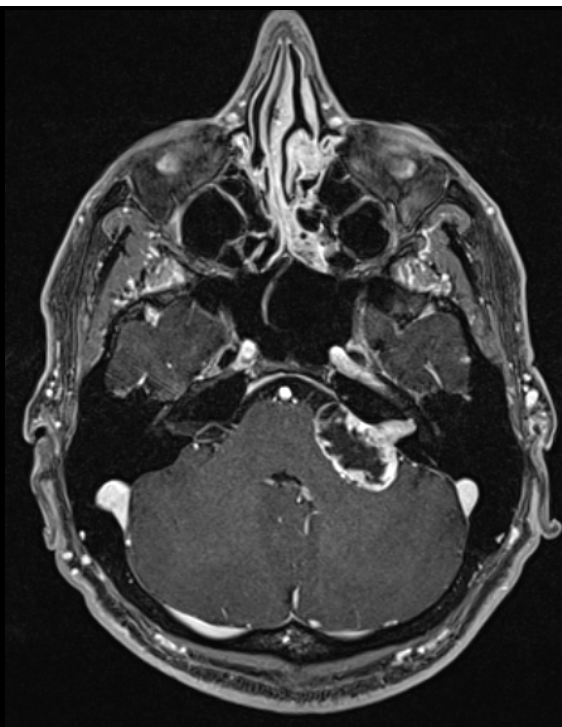

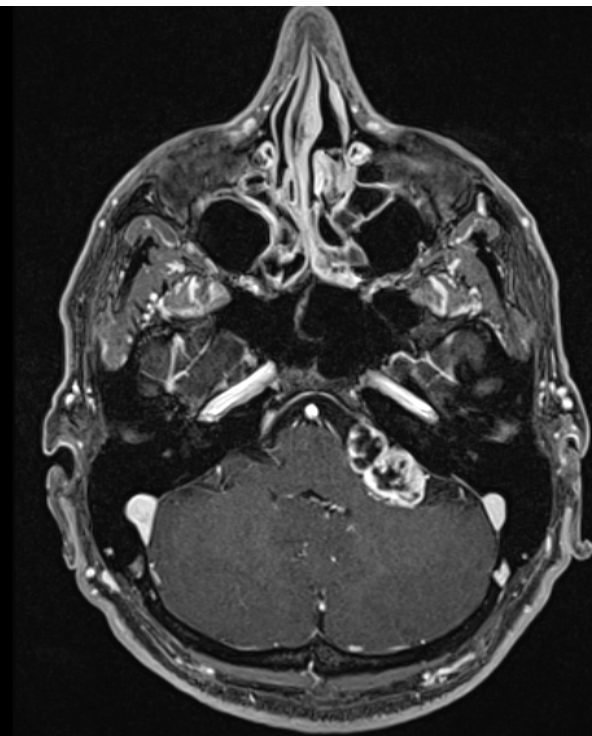

Approccio retro sigmoideo sinistro





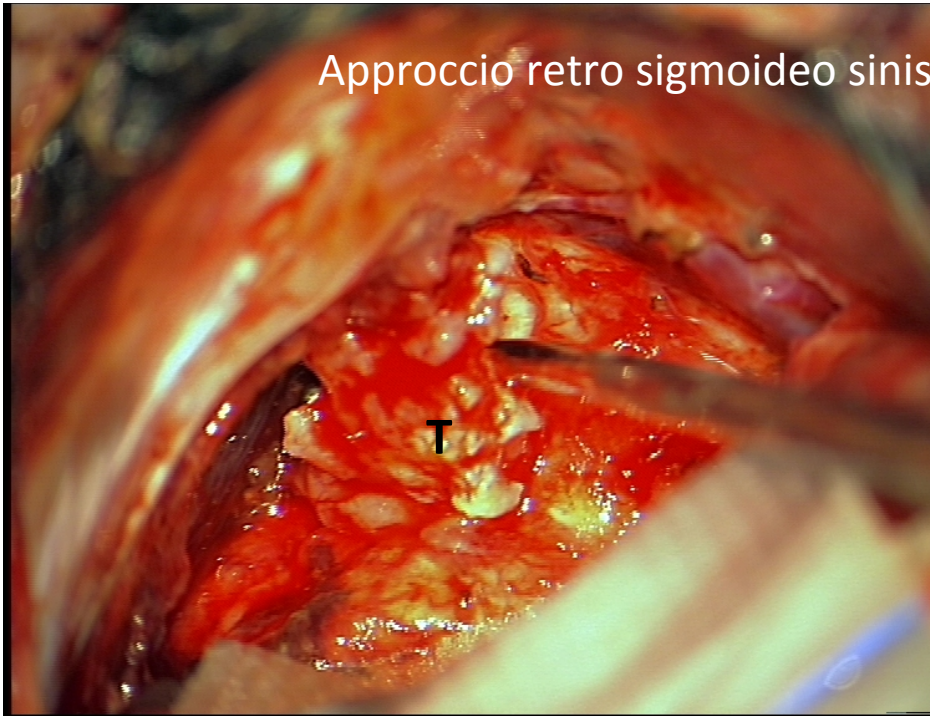

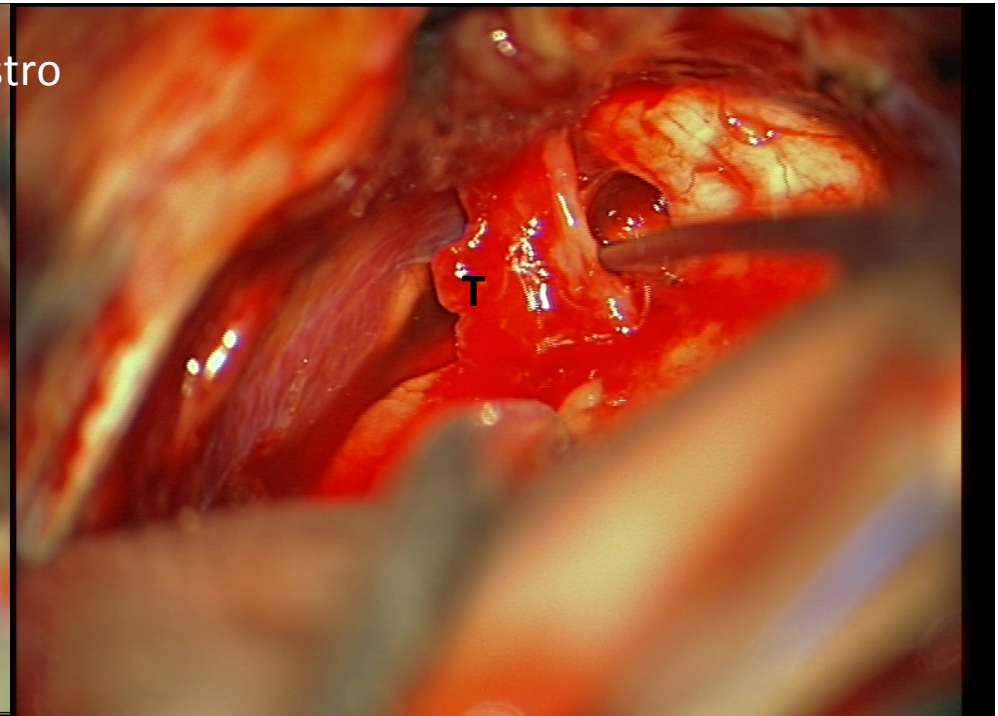

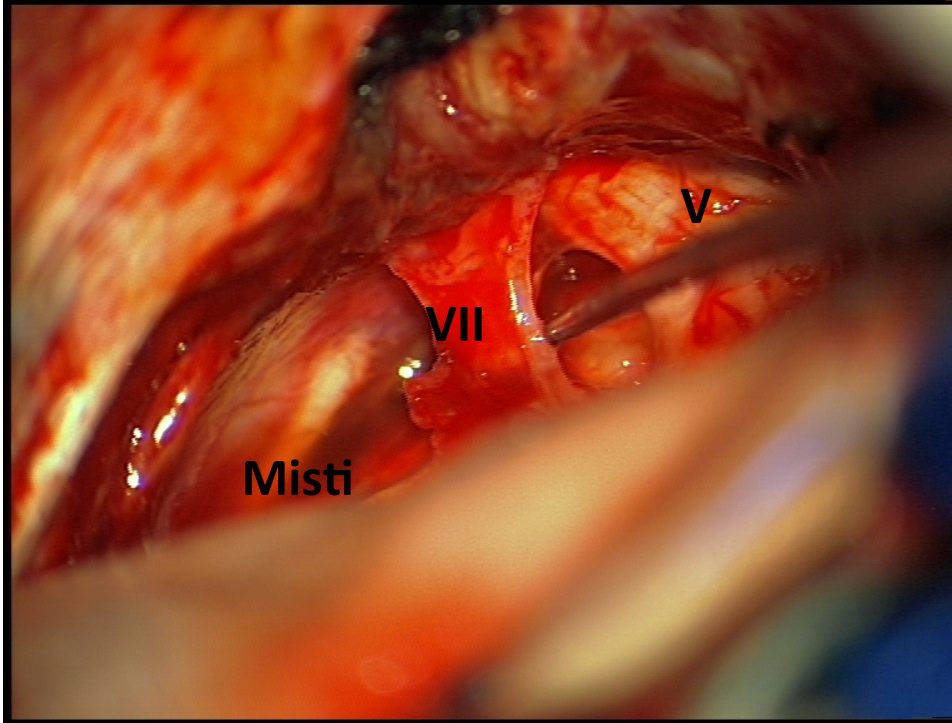

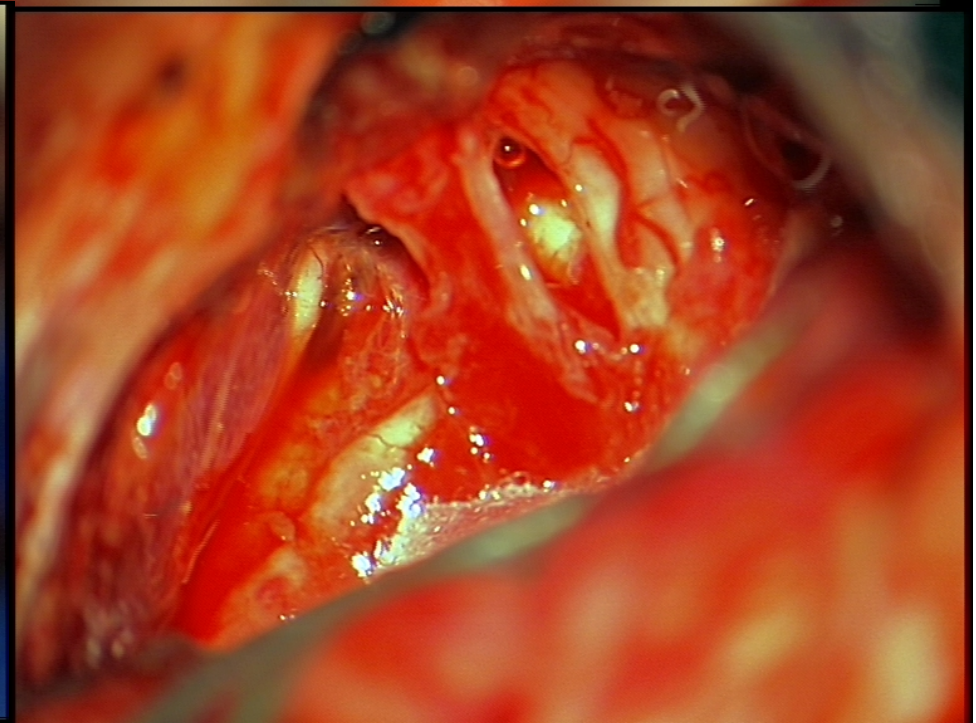

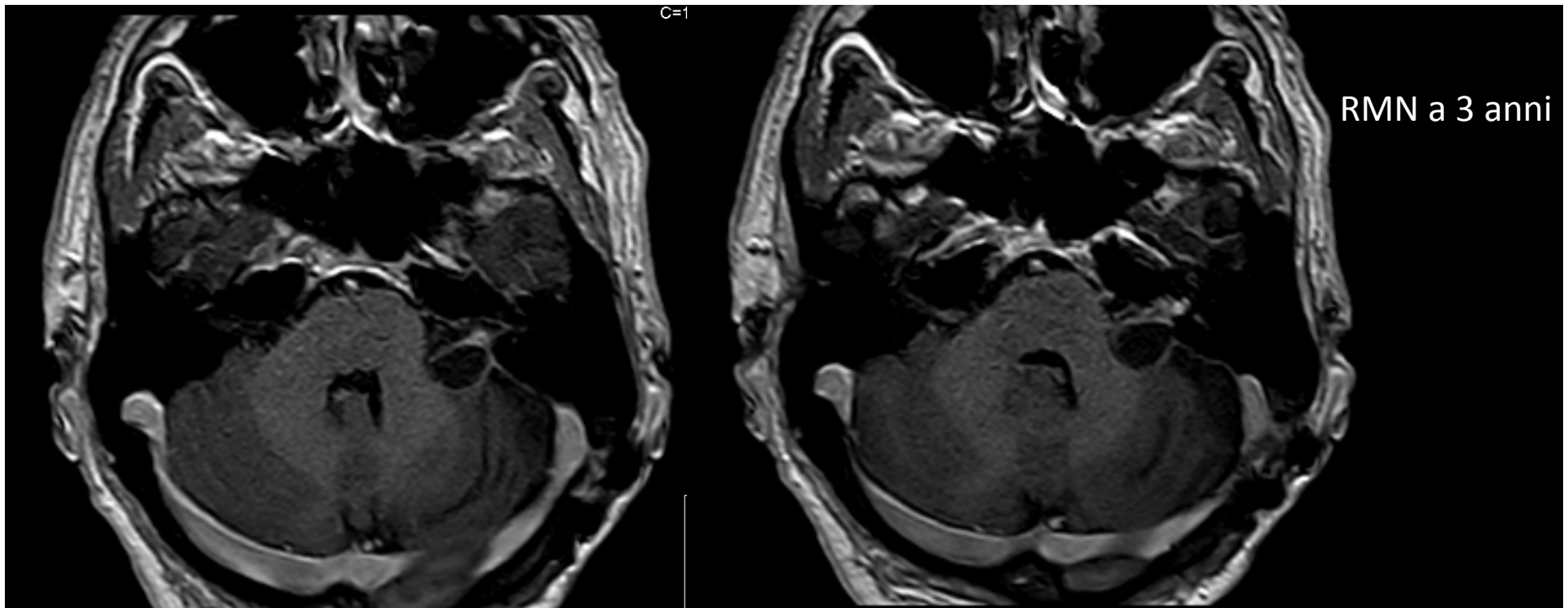

Dimesso dopo 10gg.

Minimo deficit VII nervo cranico HB 3 A., recupererà completamente in 2 mesi con HB 2



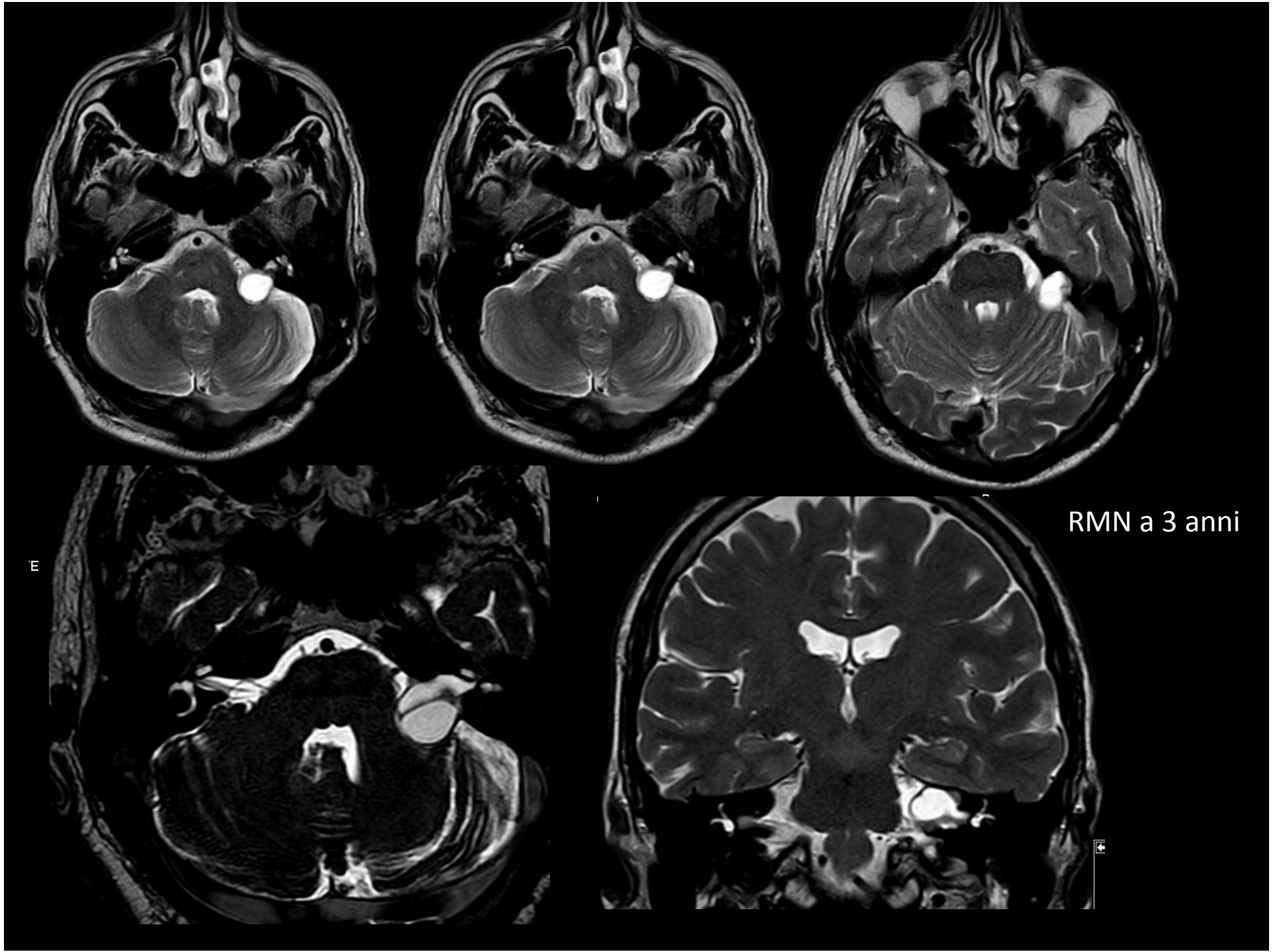

RMN a 3 anni

E